Management of Cutaneous Sinus Tract of Endodontic Origin: - Two Case Reports

Dr. Sunandan Mittal¹, Dr. Tarun Kumar², Dr. Shifali Mittal³, Dr. Jyotika Sharma⁴

¹Professor and Head, ²Professor, ^{3,4}Post graduate student, Dept of Conservative Dentistry and Endodontics

Dasmesh Institute of Research and Dental Sciences, Faridkot – Punjab- India.

ABSTRACT

Cutaneous sinus tracts of endodontic origin represents one among the many types of sinus tracts that may form on the face and neck region. They are usually present on the chin and cheek region .They are uncommon, and often misdiagnosed. A sinus tract of endodontic origin is caused by pulp necrosis followed by invasion of microorganisms causing an inflammatory lesion in the periapical area of the affected tooth. Treatment is directed towards elimination of source of infection. This article reports two cases of facial sinus tracts which were managed by endodontic treatment of the affected teeth.

Keywords: cutaneous sinus tracts, endodontic, extraoral

INTRODUCTION

Cutaneous sinus tracts of dental origin have well documented in medical been dermatological and dental literature. 1,4 They are relatively uncommon and may easily be misdiagnosed, owing to its uncommon occurrence and absence of dental symptoms. They are formed by many conditions that occur inside and outside the oral cavity. A sinus tract of endodontic origin is caused by pulp necrosis followed by invasion of microorganisms causing an inflammatory lesion in the periapical area of the affected tooth.⁵ The microbiologically induced inflammation may penetrate the alveolar bone and spread along the path of least resistance. Eventually, the inflammatory process can reach the surrounding soft tissue and form a path for drainage.2,6 The site of extraoral drainage depends on which tooth is diseased, and on specific factors such as the virulence of the microorganism and the relation between anatomy and facial muscle

attachments to determine the trajectory of the fistula (Kaban² 1980, Al-Kandari et al.⁷ 1993). treatment, Proper diagnosis, and elimination of the source of infection are a must; otherwise, it can result in ineffective and inappropriate outcome of treatment. Extraoral of odontogenic origin can misdiagnosed and confused with traumatic furuncles, bacterial injuries, infections, carcinomas, osteomyelitis, pyogenic granulomas, foreign objects and congenital fistula. Due to this array of diagnostic possibilities unsuccessful therapies are used commonly before the correct differential diagnosis is defined. The paper gives an insight of two cases of cutaneous sinus tract which after effective endodontic treatment lead to resolution of the sinus tract.

Correspondence: **Dr. Sunandan Mittal**; e-mail: **sunandanmittal@yahoo.in**

CASE REPORTS

Case Report 1

A 28 year old healthy female patient reported to Department of Conservative Dentistry and **Endodontics** with chief complaint intermittent pus discharge from an opening located on the right cheek that had been present for the past 15 days. The medical history was non-contributory. The intraoral examination revealed that tooth 16 had a deep carious lesion on the distal side with exposed Extraoral examination revealed cutaneous opening on the cheek with a purulent discharge. (Fig 1a & b). Pulp testing with an electric pulp tester and thermal test elicited non-responsiveness from the suspect tooth .An intraoral periapical radiograph revealed a periradicular radiolucency associated with tooth 16 (Fig 2). Thus, the diagnosis of pulpal necrosis with asymptomatic suppurative periradicular periodontitis with extraoral cutaneous tract was made.

A size 25 gutta-percha cone was used to trace the sinus tract from the cutaneous opening (Fig. 3). It was confirmed radiographically that the lesion was odontogenic in origin. The tract led to the root apex of distobuccal root of tooth 16 (Fig 4). Endodontic therapy in tooth 16 was started; Following Rubber Dam application, access opening was done, working length was determined, the canals were enlarged and made infection free with sodium hypochlorite and hydrogen peroxide and root canal filling was done with lateral condensation technique with gutta-percha cones. (Fig 5) Subsequently curettage of the extraoral lesion (Fig 6) was done and the extraoral opening was sutured. (Fig 7)

The patient was recalled after one week and the sutures were removed. The extraoral sinus tract was healed (Fig 8). Fig 9 shows 8 moths follow up radiograph.

Case Report 2

A 48 years old male patient reported to Department of Conservative Dentistry and Endodontics with chief complaint of swelling in the mental region for past 6 months. (Fig 10) Patient was prescribed antibiotic therapy multiple times but the lesion did not heal. An intraoral periapical radiograph revealed a periradicular radiolucency associated with tooth 32, 43 and pulpal involvement of tooth 31, 41, 42. (Fig 11) Thus, the diagnosis of pulpal with asymptomatic suppurative necrosis periradicular periodontitis with extraoral cutaneous tract was made.

Following Rubber Dam application, access opening was done i.r.t tooth 32, 31,41,42,43. Working length was determined, the canals were enlarged and made infection free with sodium hypochlorite and hydrogen peroxide and root canal filling was done with lateral condensation technique with gutta-percha cones. (Fig 12) Calcium Hydroxide was used as intracanal medicament.

Patient was recalled after one week and non surgical root canal therapy lead to resolution of the swelling. (Fig 13) Figure 14 shows 8 months follow up radiograph depicting successful healing.

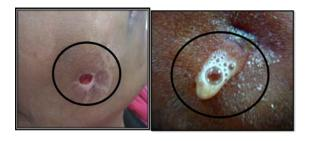

Fig 1a & b: - preoperative photographs

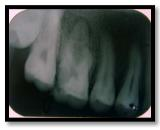

Fig 2: preoperative radiograph

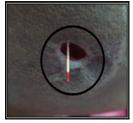

Fig 3: insertion of gutta percha into sinus tract

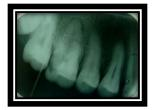

Fig 4: tracing sinus tract with gutta percha

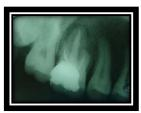

Fig 2: Post obturation radiolograph 16

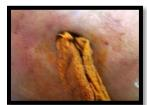

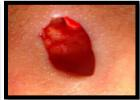

Fig 6 :- Curettage of the lesion

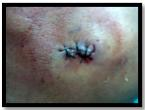

Fig 7: Suturing

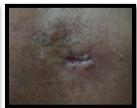

Fig 8: post operative photograph:- healed sinus

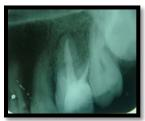

Figs 9: 8 months follow up radiograph

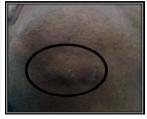

Fig 10: preoperative photograph

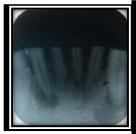

Figs 11: preoperative radiograph

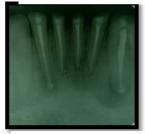

Figs 12: post obturation radiograph up radiograph

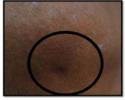

Figs 13: post operative radiograph



Figs 14: 8 month follow up radiograph

DISCUSSION

A cutaneous sinus may develop in as early as a few weeks or as late as 30 years.8 Approximately 80% of reported cases are associated with mandibular teeth and 20% with maxillary teeth. The most common areas of involvement are the mental and submental regions. Other sites of drainage are the cheek, canine space, nasolabial fold, nose, upper lip and inner canthus of the eye. 9 The evaluation of a cutaneous sinus tract must begin with a thorough medical history and awareness that any cutaneous lesion of the face and neck could be of dental origin. A sinus tract prevents swelling or pain from pressure build-up, because it provides drainage from the primary odontogenic site.¹⁰ Palpation of the involved area often reveals a cordlike tract attached to the underlying alveolar bone (maxilla or mandible) in the area of the suspected tooth. If the sinus tract is patent, a lacrimal probe or gutta-percha cone can be introduced into the sinus opening and passed through the sinus until it meets the area of the tooth. An intraoral periapical radiograph should then be exposed with the probe in situ pointing to the origin of the pathosis, which is usually a nonvital tooth, but in edentulous patients could be a retained tooth fragment, an impacted tooth, or an odontogenic cyst. Pulp tests should then be performed on the suspect tooth and the adjacent teeth, because more than one tooth may be pulpally involved and associated with the cutaneous odontogenic sinus tract

Laskin¹¹ has elaborated on the physiologic and anatomic factors that influence the spread and ultimate localization of dental infections. Stoll and Solomon⁴ also emphasized that the ultimate path of the sinus (irrespective of the source) depends on several factors, most

importantly the anatomy of tooth involved, muscular attachments to the jaw, fascial planes of the neck, and involvement of permanent or deciduous teeth. Cutaneous rather than intraoral lesions are likely to occur if the apices of teeth are superior to maxillary muscle attachments or inferior to mandibular muscle attachments. The clinical differential diagnosis includes pustule, actinomycoses, osteomyelitis, orocutaneous fistula, neoplasms, local skin infections (carbuncle and infected epidermoid cyst), pyogenic granuloma, chronic tuberculosis, and gumma of tertiary syphilis. 12 Nonsurgical endodontic therapy is the treatment of choice if the tooth is restorable. Extraction is indicated Winstock¹³ for nonrestorable teeth. recommends excision of the cutaneous lesion and sinus in continuity at the time of treatment of the dental pathology with immediate plastic repair of the cutaneous site. Kwapis and Baker¹⁴ believe that because a sinus tract heals by scar formation, its effects on skin depression are most noticeable during facial movements like mastication or speaking; thus, it should be removed concomitantly at the time of treatment. But most authors believe that once the primary odontogenic cause is removed, the sinus tract and cutaneous lesion heal without treatment. Healing occurs by secondary intention in most cases. Cosmetic surgical treatment may be required at a later date if the healing results in cutaneous retraction or dimpling.

CONCLUSION

Cutaneous facial sinus tracts of odontogenic origin are often initially misdiagnosed and inappropriately treated. Correct diagnosis and treatment will result in predictable and rapid healing of these lesions.

REFERENCES

- 1. Lewin-Epstein J, Raicher S, Aziz B. Cutaneous sinus tracts of dental origin. Arch Dermatol1978; 114:1158-1161.
- 2. Kaban LB. Draining skin lesions of dental origin: the path of spread of chronic odontogenic infection. Plast Reconstr Surg 1980; 66:711-717.
- McWalter GM, Alexander JB, delRio CE, Knott JW Cutaneous sinus tracts of dental etiology. Oral Surg Oral Med Oral Pathol 1988; 66:608-614.
- 4. Stoll HL, Solomon HA.Cutaneous sinuses of dental origin.JAMA1963; 184:120-124.
- Pasternak-Junior B, Teixeira CS, Silva-Sousa YTC, Sousa-Neto MD. Diagnosis and treatment of odontogenic cutaneous sinus tracts of endodontic origin: three case studies. Int Endod J 2009; 42:271–276.
- Cioffi GA, Terezhalmy GT, Parlette HL Cutaneous draining sinus tract: an odontogenic etiology. Journal of the American Academy of Dermatology1986; 14: 94–100.
- 7. Al-Kandari AM, Al-Quound OA, Ben-Naji A, Gnanasekhar JD Cutaneous sinus tracts of dental origin to the chin and cheek. Quintessence International 1996; 24: 729–33.
- 8. Tidwell E, Jenkins JD, Ellis CD, Hutson B, Cederberg RA.Cutaneous odontogenic sinus tract to the chin: a case report. Int Endod J 1997; 30:352-355.
- 9. Pallav Mahesh Patni, Pradeep Jain, MB Prashanth, Neeta Jain, Mona Jain Patni .Nonsurgical management of an extraoral cutaneous sinus tract of odontogenic origin: an endodontic challenge. ENDO (Lond Engl)2010 ;4:285–291.
- 10. Robert JB, Joseph L. A dermatologic lesion resulting from a mandibular molar with periradicular pathosis. Oral Surg J1981; 52:210-2.
- 11. Laskin DM. Anatomic considerations in diagnosis and treatment of odontogenic infections. J Am Dent Assoc 1964; 69:308-316.
- 12. Neelam Mittal Pooja Gupta Management of Extra Oral Sinus Cases: A Clinical Dilemma. Journal of endodontics 2004; 30:541-547
- 13. Winstock D. Four cases of external facial sinuses of dental origin. Proc R Med 1959; 52:749–51.
- 14. Kwapis BW, Baker WD. Cutaneous fistula of dental origin. J Oral Surg1956; 14:319